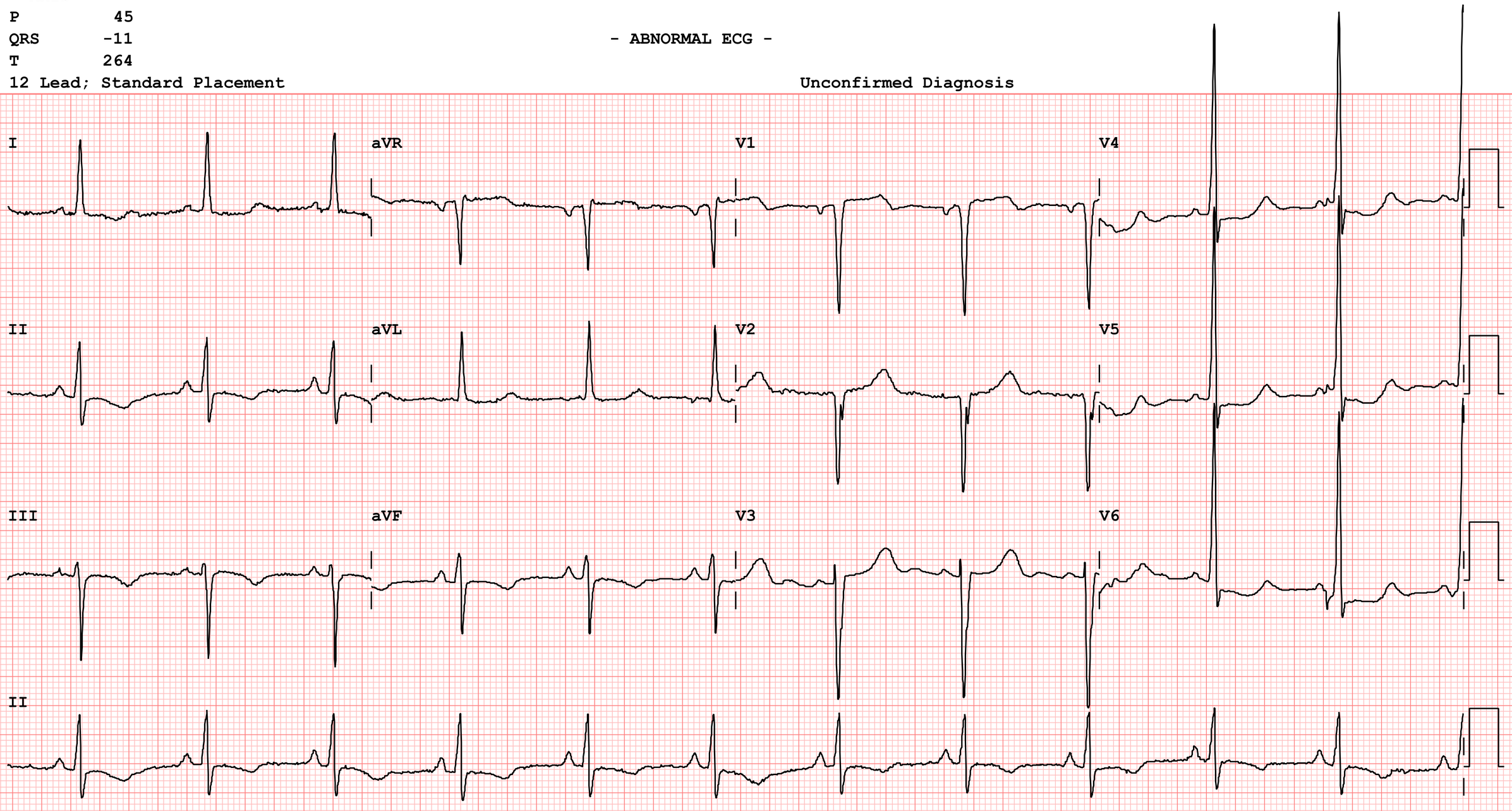
AJMERA SHAKARAMMA 08/07/2021 13:24:37

72 Years Female SRINIVASA HEART CENTRE,HNK,WGL.

Rate	70	. SINUS RHYTHM	normal P axis, V-rate 50- 99
RR	857	. PROBABLE LEFT ATRIAL ENLARGEMENT	P >50mS, <-0.10mV V1
PR	151	. LVH WITH SECONDARY REPOLARIZATION ABNORMALITY	multi-LVH criteria, abnrm ST-T
QRSD	91	. ANTERIOR Q WAVES, POSSIBLY DUE TO LVH	Q >30mS, V1 V2 & LVH
QT	482	. PROLONGED QT INTERVAL	QTc >500mS
QTcB	521		
QTcF	507		
--AXIS--			
P	45		
QRS	-11		
T	264		

- ABNORMAL ECG -

12 Lead; Standard Placement Unconfirmed Diagnosis



Device: Speed: 25 mm/sec Limb: 10 mm/mV Chest: 10.0 mm/mV F 60~ 0.15-150 Hz 100B CL? P?